Case Report / Olgu Sunumu

An Unusual Foreign Body in Stomach: Dining Fork

Midede Sıradışı Bir Yabancı Cisim: Yemek Çatalı

Cemil KAVALCI,¹ Atakan SEZER,² İrfan ÇOŞKUN²

Departments of ¹Emergency Medicine and ²General Surgery, Medical Faculty of Trakya University, Edirne

Submitted / Başvuru tarihi: 10.02.2009 Accepted / Kabul tarihi: 21.04.2009

An 18-year-old male patient applied to the emergency department with complaint of fork swallowing. Abdominal film of the patient showed meal fork in the stomach. Laboratory signs of the patient were normal. The fork in the stomach of the patient was removed surgically.

Key words: Emergency; fork; foreign body.

18 yaşında erkek hasta acil servisimize çatal yutma şikayeti ile başvurdu. Çekilen karın grafisinde midede çatal olduğu görüldü. Hastanın laboratuvar bulguları normal değerlerdeydi. Hastanın midesindeki çatal cerrahi olarak çıkarıldı.

Anahtar sözcükler: Acil; çatal; yabancı cisim.

Some foreign bodies (FBs) result in immediately apparent complications, whereas others remain asymptomatic and undetected. Malpractice lawsuits against emergency physicians regarding failure to diagnose or treat retained FBs result in the fifth highest amount of indemnity awards paid to patients.^[1]

CASE REPORT

An 18-year-old male patient applied to the emergency department with complaint of fork swallowing. During anamnesis, it was learnt that he had eaten yoghurt together with fish for lunch, then he had been worried about poisoning and while trying to vomit with fork, he had swallowed the fork. Epigastric tenderness was observed during physical examination. Abdominal film of the patient showed meal fork in the stomach (Fig. 1). Laboratory signs of the patient were normal. The fork in the stomach of the patient was removed surgically and the patient was discharged two days later.

DISCUSSION

Literature scanning shows that FBs, such as coin, battery, needle, bottle, glass, etc. are frequently encountered inside the gastrointestinal system.^[2-5] However, no fork aspiration was encountered so far. Possibly, this is the first case in the literature. Treatment depends on the swallowed object. While sharp objects

Trakya Univ Tip Fak Derg 2009;26(3):281-282

Presented at the 5th National Emergency Medicine Congress, April 19-22, 2009, Belek, Antalya, Turkey (5. Ulusal Acil Tıp Kongresi'nde poster olarak sunulmuştur, 19-22 Nisan 2009, Belek. Antalya).

Correspondence (İletişim adresi): Dr. Cemil Kavalcı. Trakya Üniversitesi Tıp Fakültesi Acil Tıp Anabilim Dalı, 22030 Edirne. Tel: 0284 - 235 76 41 Fax (Faks): 0284 - 235 50 35 e-mail (e-posta): cemkavalci@yahoo.com

[©] Trakya Üniversitesi Tıp Fakültesi Dergisi. Ekin Tıbbi Yayıncılık tarafından basılmıştır. Her hakkı saklıdır.

[©] Medical Journal of Trakya University. Published by Ekin Medical Publishing. All rights reserved.

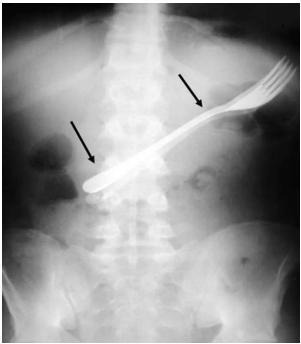

Fig. 1. Fork in the stomach on abdominal X-ray.

and batteries are surgically removed, blunt objects like coins are expected to be discarded

with defecation.^[6] This article aims to remind the need that general public must be informed that myths such as eating fish together with yoghurt causes poisoning are not real as well as to present atypical foreign body in the stomach.

REFERENCES

- 1. Ozsarac M, Demircan A, Sener S. Glass foreign body in soft tissue: possibility of high morbidity due to delayed migration. J Emerg Med 2008 [Epub ahead of print]
- Ramos R, Duarte P, Vicente C, Casteleiro C. Upper gastrointestinal bleeding triggered by foreign body ingestion. Rev Esp Enferm Dig 2008;100:238-9. [Abstract]
- 3. Zippi M, Febbraro I, De Felici I, Mattei E, Pica R, Traversa G, et al. Foreign bodies in the upper gastrointestinal tract. Personal experience. Clin Ter 2007;158:291-5. [Abstract]
- 4. Smith MT, Wong RKH. Foreign bodies. Gastrointest Endosc Clin N Am 2007;17:361-82.
- 5. Lee TH, Kang YW, Kim HJ, Kim SM, Im EH, Huh KC, et al. Foreign objects in Korean prisoners. Korean J Intern Med 2007;22:275-8.
- 6. Telford JJ. Management of ingested foreign bodies. Can J Gastroenterol 2005;19:599-601.